# Abdominal Actinomycosis

Shah Md. Badruddoza<sup>1</sup>, Rukhshana Akhter Jahan<sup>2</sup>

## **ABSTRACT**

This case report describes abdominal Actinomycosis of the greater omentum which was detected accidentally in a patient who had been suffering from right lower quadrant abdominal pain mimicking acute appendicitis. She had history of previous appendisectomy. During surgery multifocal masses were detected in greater omentum, suspicious of inflammation. She had partial omentectomy done and the specimen was sent for histopathological examination. The histopathological examination confirmed it to be Actinomycosis. The patient had an intensive antibiotic therapy prescribed in order to prevent a disease relapse because it was not sure whether the remaining part of omentum was affected by microscopic Actinomycosis.

KEY WORDS: Abdominal Actinomycosis.

Pak J Med Sci January - March 2011 Vol. 27 No. 1 206-207

How to cite this article:

Badruddoza SMd, Jahan RA. Abdominal Actinomycosis. Pak J Med Sci 2011;27(1):206-207

## INTRODUCTION

Actinomyces spp. cause a chronic suppurative, granulomatous disease, which is characterized clinically by extensive abscess formation, recurrent draining of sinuses and fistulae. The histological hallmark is the presence of so-called "sulphur granules". Actinomyces spp. are gram positive, non-motile, unencapsulated, non-spore forming, anaerobic bacterias which colonize in the normal flora of the oral cavity, the gastro-intestinal system and the female genital tract. There are six types of actinomyces defined that cause Actinomycosis in humans. A. israelii is the most common Actinomyces spp. Actinomycosis

presents in different clinical forms: cervicofacial, thoracic, abdominal and cerebral Actinomycosis.<sup>4</sup> The most common clinical forms are cervicofacial and abdominal Actinomycosis. The patients with abdominal Actinomycosis may present with abdominal mass and or abscess. In this case, it was initially diagnosed as colon tumor before surgery. Definite diagnosis of abdominal Actinomycosis was only made on histopathological examination.

# **CASE REPORT**

A 45 years old woman with right lower quadrant pain, fever and vomiting that persisted for three days was admitted to a hospital. On physical examination, her pulse rate was 96-beats/min, her body temperature was 37.4°c and she had tenderness and rebound pain in the right lower quadrant of the abdomen. The laboratory findings were within normal limits. The patient had history of appendisectomy one year back. Because the patient's clinical signs suggested acute abdomen, surgery was performed. Multiple masses about 1cm in size were found on the greater omentum. The abscesses were excised and partial resection of greater omentum was done. Pathological and light microscopic examination showed Actinomyces colonies between inflammatory cells (Fig-1). Postoperatively the patient received antibiotic intravenously each day for 14 days, followed by antibiotic orally three times a day for three months.

- Shah Md Badruddoza,
  - Professor
- Rukhshana Akhter Jahan, Lecturer
- Department of Pathology, Rajshahi Medical College, Rajshahi, Bangladesh.

Correspondence:

Dr. Shah Md. Badruddoza, Professor, Department of Pathology, Rajshahi Medical College, Rajshahi, Bangladesh.

E-mail: smbdbd22@gmail.com

\* Received for Publication: June 4, 2010
\* Revision Received: August 26, 2010
\* Revision Accepted: August 29, 2010

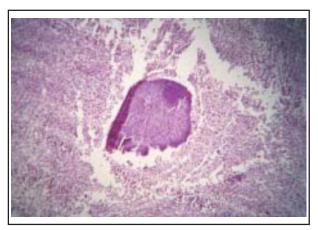

Fig-1: On histologic examination, the abscesses show Actinomyces colonies between inflammatory cells (hematoxytin-eosin stain, original magnification 400).

#### DISCUSSION

In this case a 45 years old woman presented with right lower quadrant abdominal pain, fever and vomiting. The laboratory finding were within normal limit. The patient had a past history of appendisectomy and no history of IUCD use. Abdominal Actinomycosis is a rare and insidious clinical entity.<sup>5,6</sup> It should be considered in the diagnosis of a patient who presents with non-specific symptoms and signs including fever, a palpable mass and leukocytosis.<sup>6</sup> Recognized causal associations and differential diagnosis include a history of appendicitis, diverticulitis, and inflammatory bowel disease, use of an intrauterine contraceptive device, neoplasm, intestinal tuberculosis and open or laparoscopic surgery.6-8 The definitive diagnosis of Actinomycosis requires microscopic proof of either the pathogen itself or the presence of specific "sulfur granules". 6,7 Organisms can be identified by immunofluorescence.9

Milojkovi M et al showed a case of asymptomatic primary Actinomycosis of the greater omentum. That patient had history of intrauterine contraceptive device. <sup>10</sup> Karagulle E et al reported a case of abdominal Actinomycosis. The patient had right lower quadrant abdominal pain mimicking acute appendicitis. <sup>11</sup>

A combination of long term antibiotic therapy and adequate surgery is necessary to ensure the complete eradication of Actinomycosis because of the large amount of reactive fibrosis formed by the infection.<sup>12</sup> However, recent studies have shown that a combination of complete surgical resection followed by short term antibiotic treatment is effective therapy.<sup>8</sup>

#### CONCLUSION

Actinomycosis must be considered in the differential diagnosis of intestinal tuberculosis, amoeboma, chronic appendicitis, regional enteritis and colon carcinoma.

## REFERENCES

- Smego RA. Jr, Fogila G. Actinomycosis. Clin Infect Dis 1998;26:1255-1261.
- Tamer A, Gunduz Y, Karabay O, Mert A. Abdominal Actinomycosis: A report of two cases. Acta Chir Belg 2006;106:351-353.
- 3. Hamid D, Baldauf JJ, Cuenin C, Ritter J. Treatment strategy for pelvic Actinomycosis: A case report and review of the literature. Eur J Obstet Gynecol Repord Biol 2000;89:197-200.
- Bullock WE. Actinomycosis. In: Mandell G. L. (eds.). Cecil Textbook of Medicine, Vol 2. Philadelphia: W.B. Saunders Company, 1992: 1723-1725.
- Russo TA. Agents of Actinomycosis. In: Mandell GL, Bennett JE, Dolin R, editors. Principles and practice of infectious diseases. New York: Churchill Livingstone 2005;2924-2934.
- Huang CJ, Huang TJ, Hsieh JS. Pesudocolonic carcinoma caused by abdominal Actinomycosis: Report of two cases. Int J Colorectal Dis 2004;19:283-286.
- Abela J, Sciberras J, Meilaak M, Felice AG, Degaetano J. Omental Actinomycosis presenting with right lower quadrant abdominal pain. J Clin Pathol 2004;57(6):671.
- Koren R, Dekel Y, Ramadam E, Veltman V, Dreznik V. Periappendiceal Actinomycosis mimicking maligancy report of a case. Pathol Res Pract 2002;198:441-443.
- Levinson W, Jawete E. Medical Microbiology & Immunology. 7th edition. USA. Mcgraw Hill Company, 2003: 149.
- Milojkovi M, Mrela M. A case of asymptomatic primary Actinomycosis of the greater omentum in the patient with intrauterine contraceptive device. Coll Antropol 2007;4:1169-1171.
- Karagulle E, Turan H, Turk E, Kiyici H, Yildirim E, Moray G. Abdominal Actinomycosis mimicking acute appendicitis. Can J Surg 2008;51(5):E109-E110.
- Atad J, Hallak M, Sharon A, Kitzes R, Kelner Y, Abramovici H. Pelvic Actinomycosis. Is long-term antibiotic therapy necessary? J Reprod Med 1999;44:939-944.